



ISSN: 1309-8414

December 2015 | Volume 24 | Number 6

TJG

The Turkish Journal of Gastroenterology



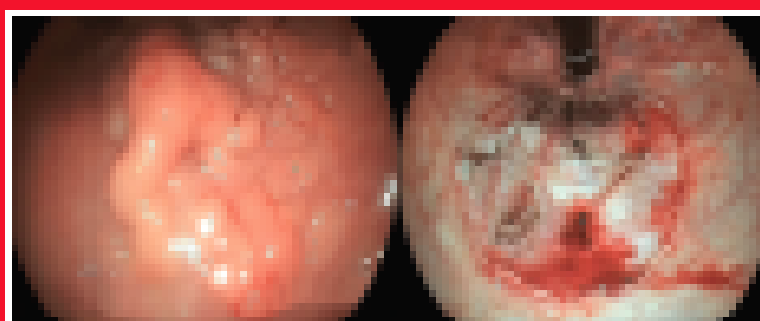

*Circular type lesions in the colon before and
after antineoplastic treatment
(see page 535)*

Indexed in SCI-Expanded

www.tjgastro.org